

LAQ DIAGRAMS

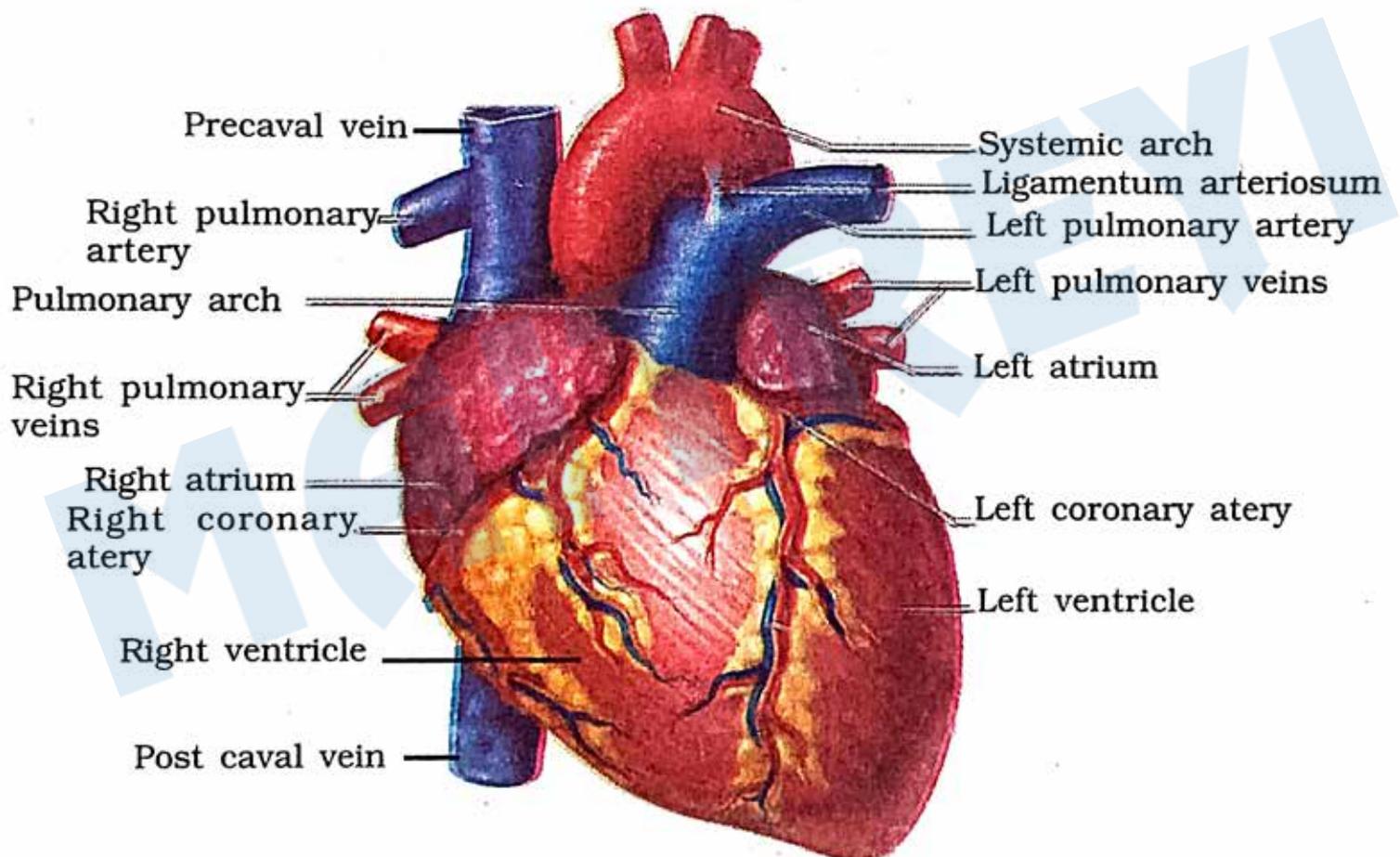

Figure 2.2 External structure of the heart.

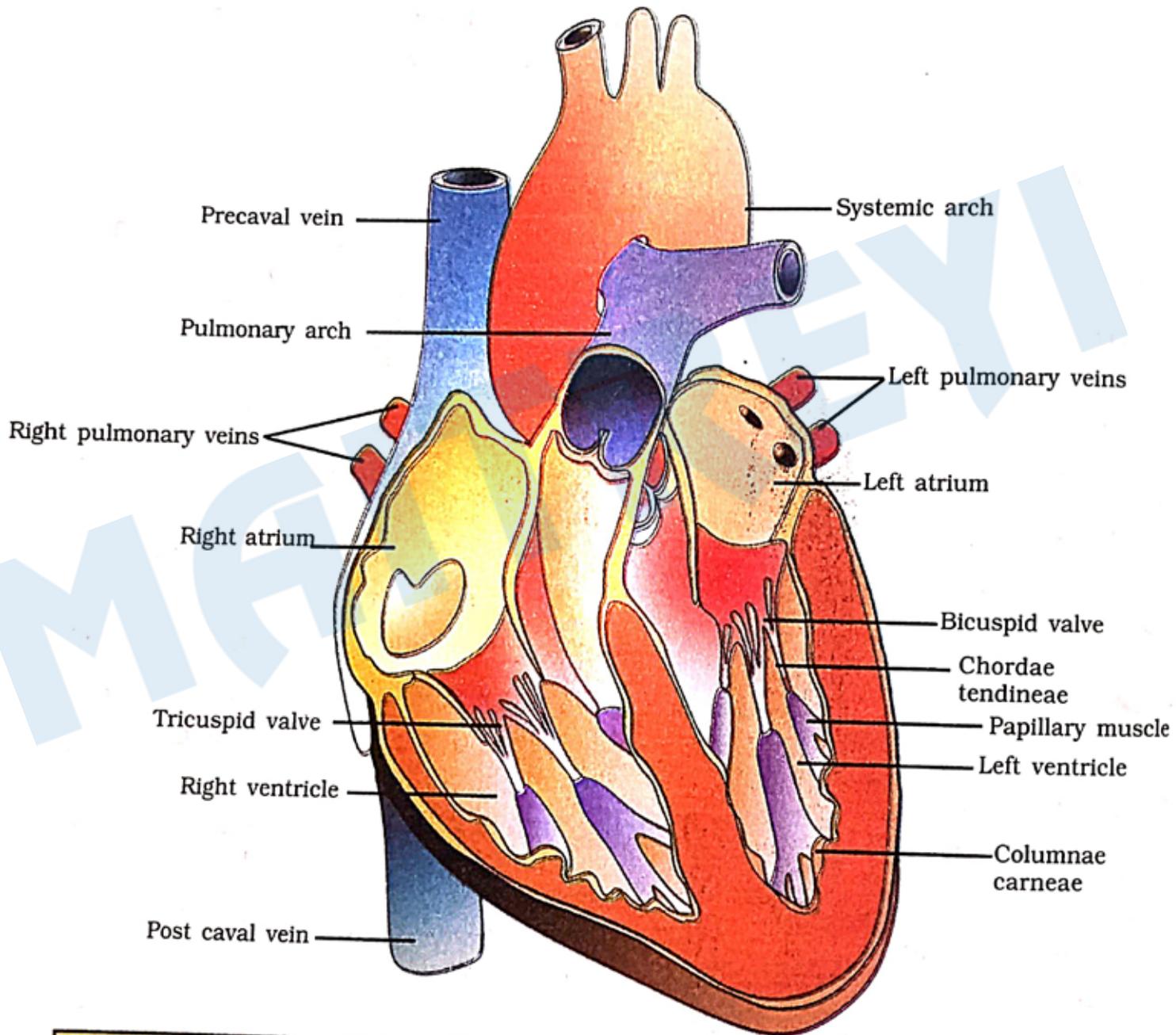

Figure 2.3 Internal structure of the Heart.

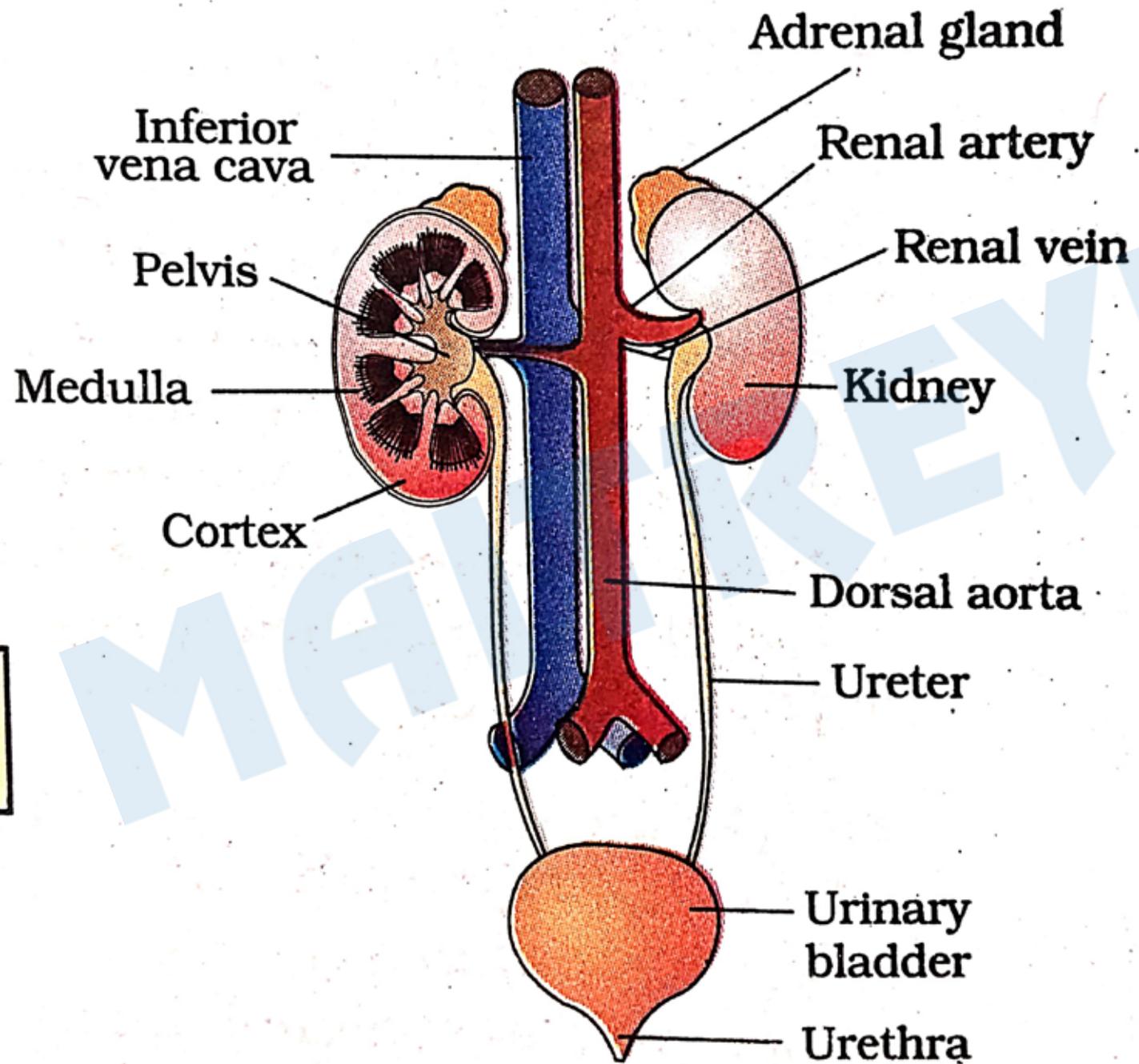

Figure 2.6 Human urinary system

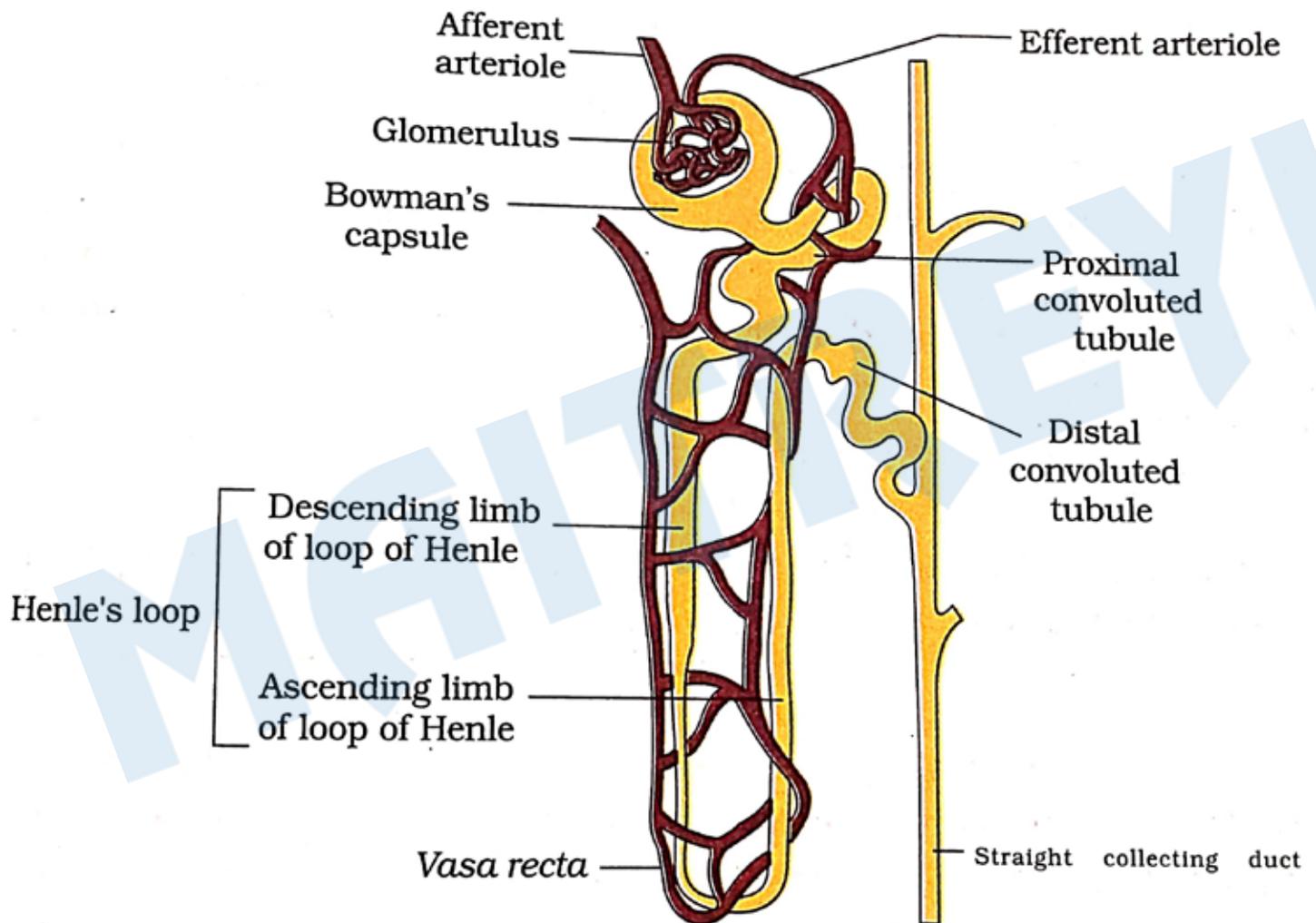

Figure 2.9 A diagrammatic representation of a nephron showing blood vessels, collecting duct and tubule

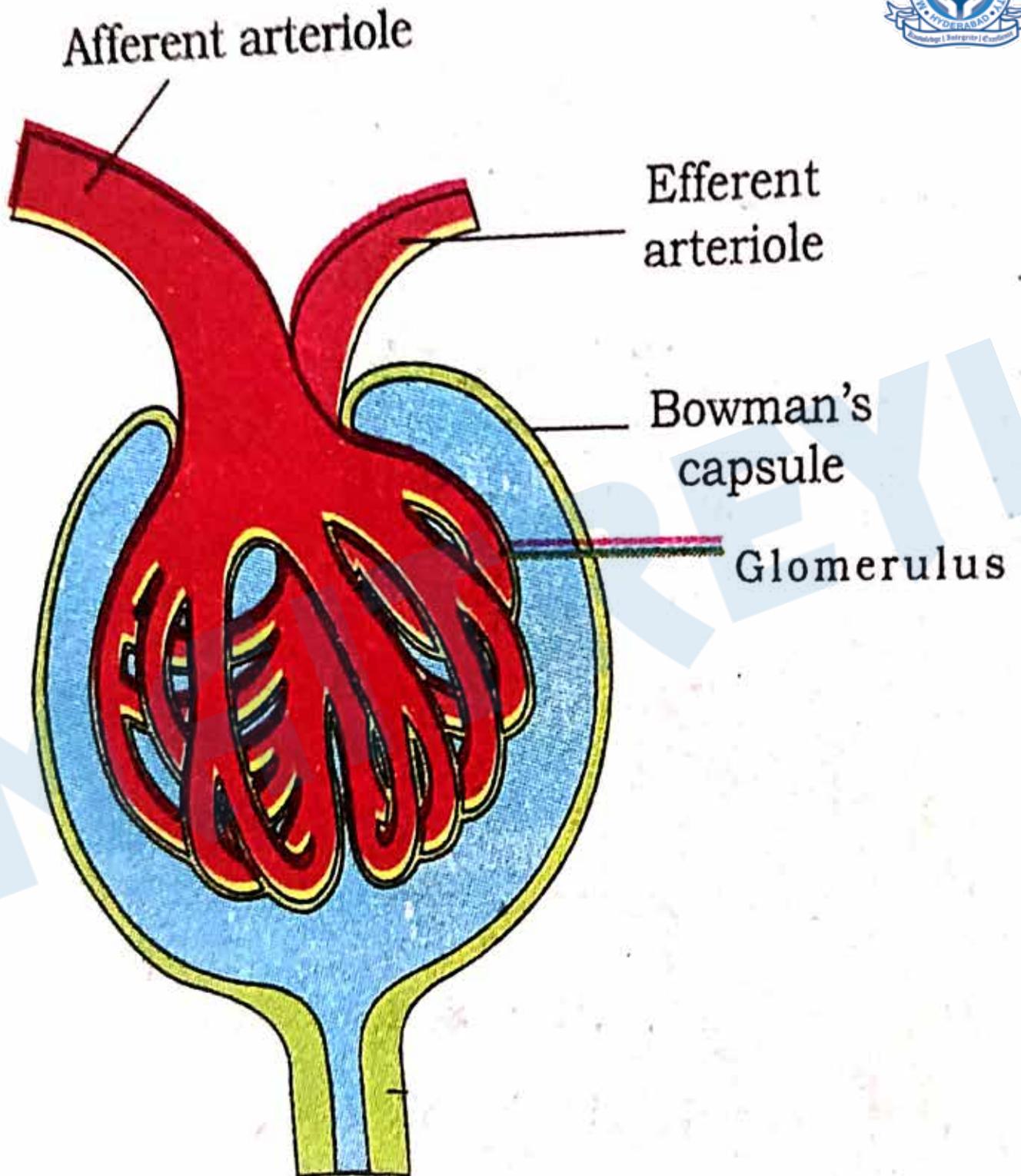

Figure 2.8 Malpighian body (renal corpuscle)

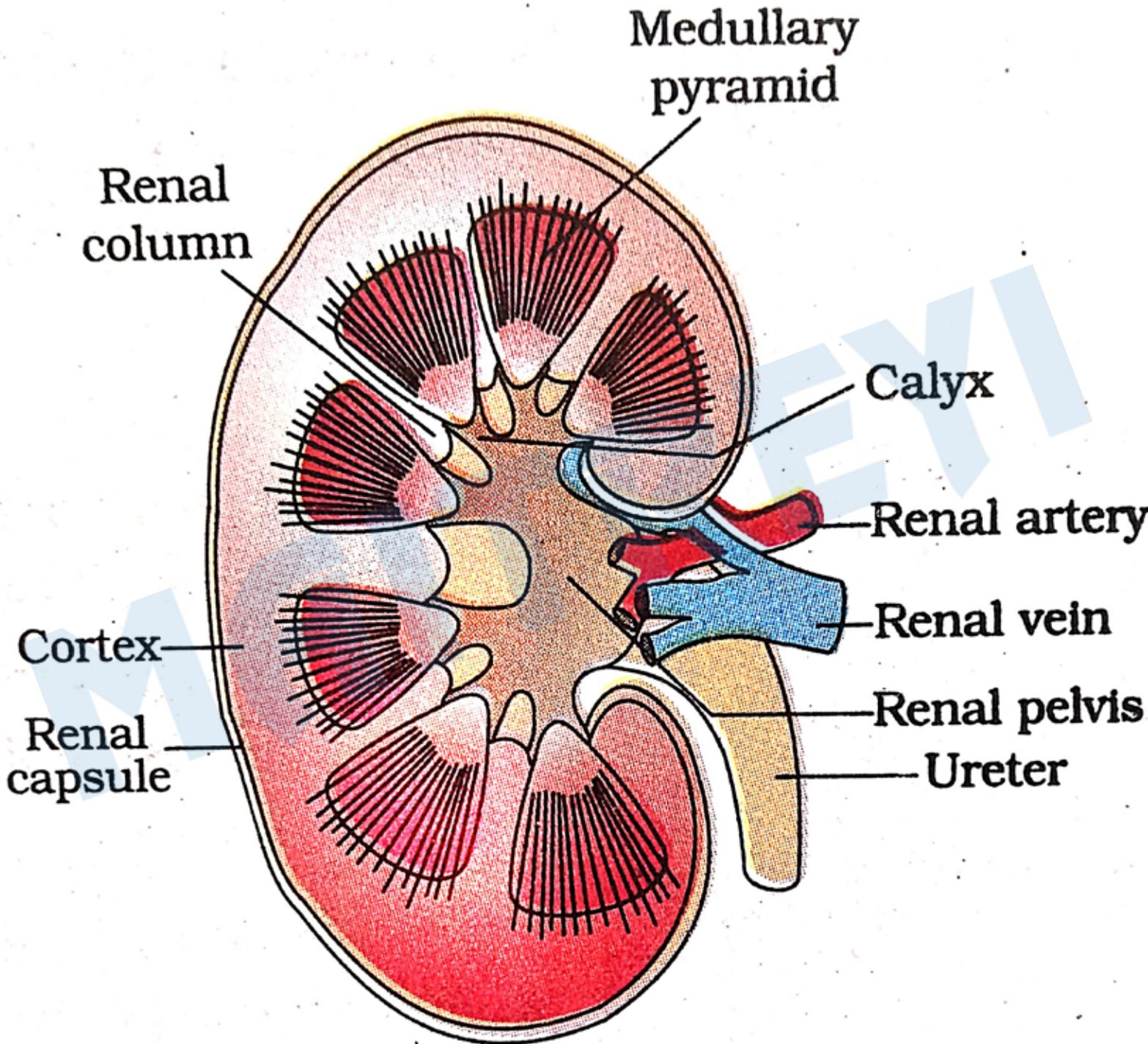

Figure 2.7 L.S of Kidney

Ventricles of the human brain

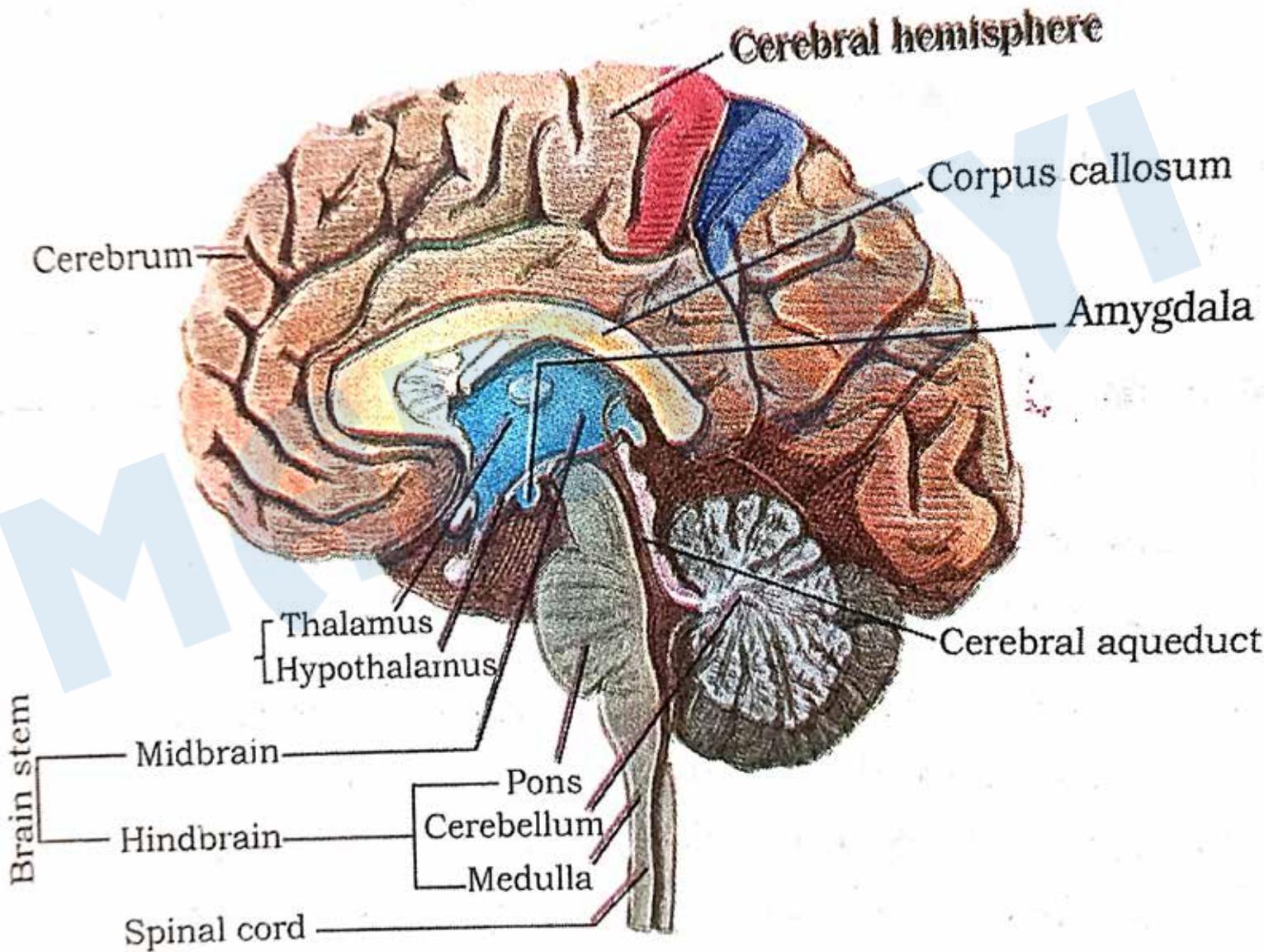

Figure 3.15 Sagittal section of human brain

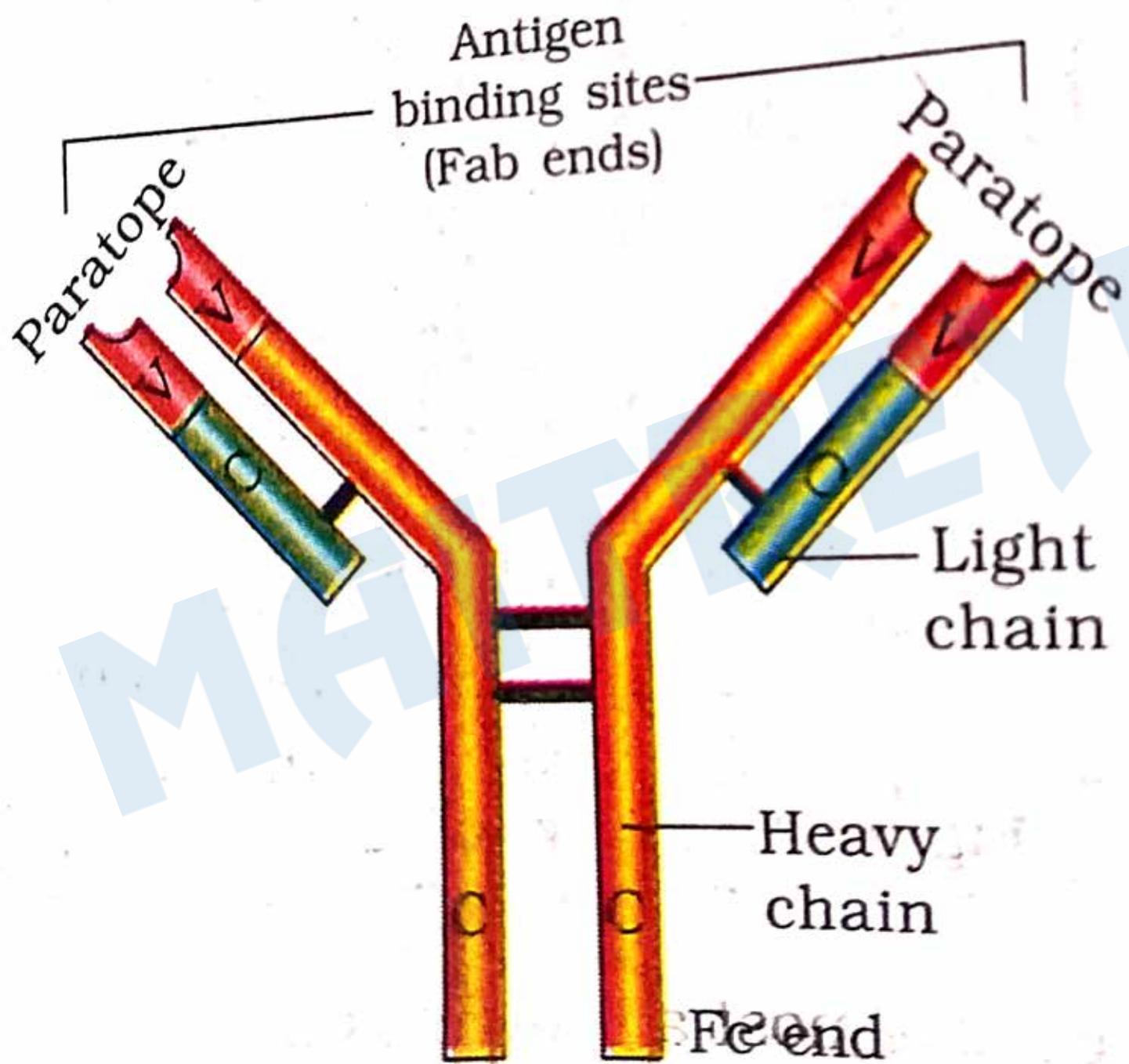

Figure 4.10 Structure of Antibody ¹⁰¹

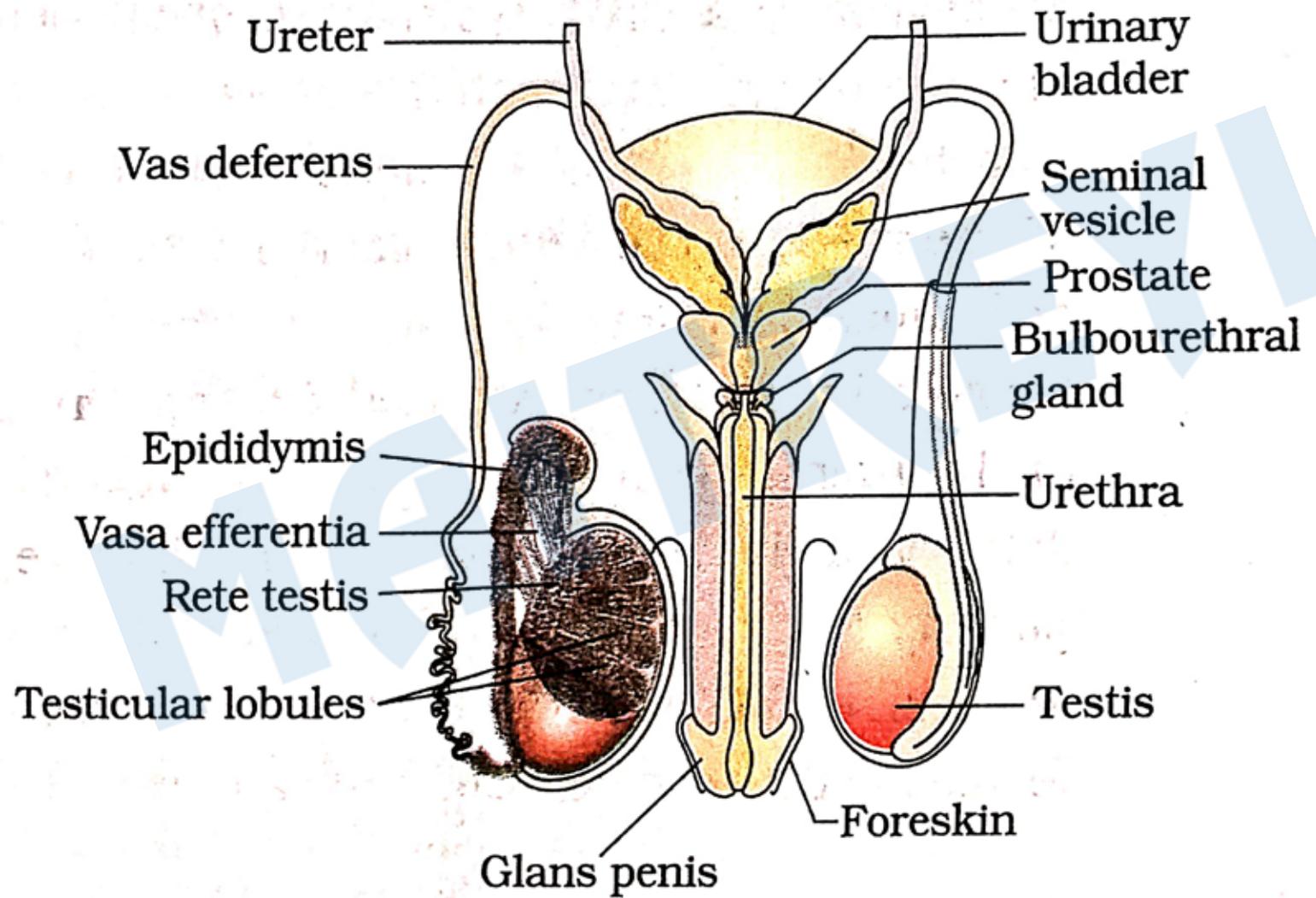

Figure 5.1(b) Diagrammatic view of male reproductive system

Zoology

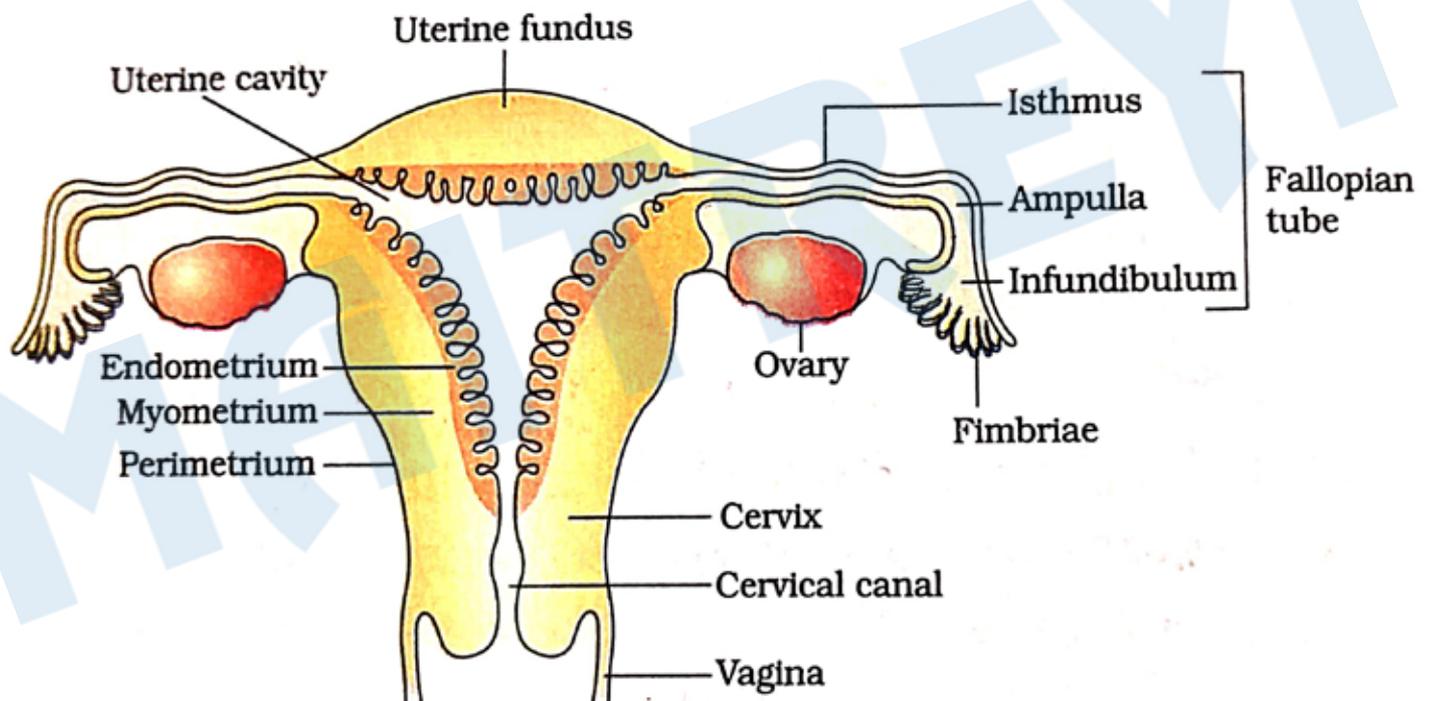

Figure 5.3(b) Diagrammatic sectional view of the female reproductive system

Proximal convoluted tubule

Distal convoluted tubule



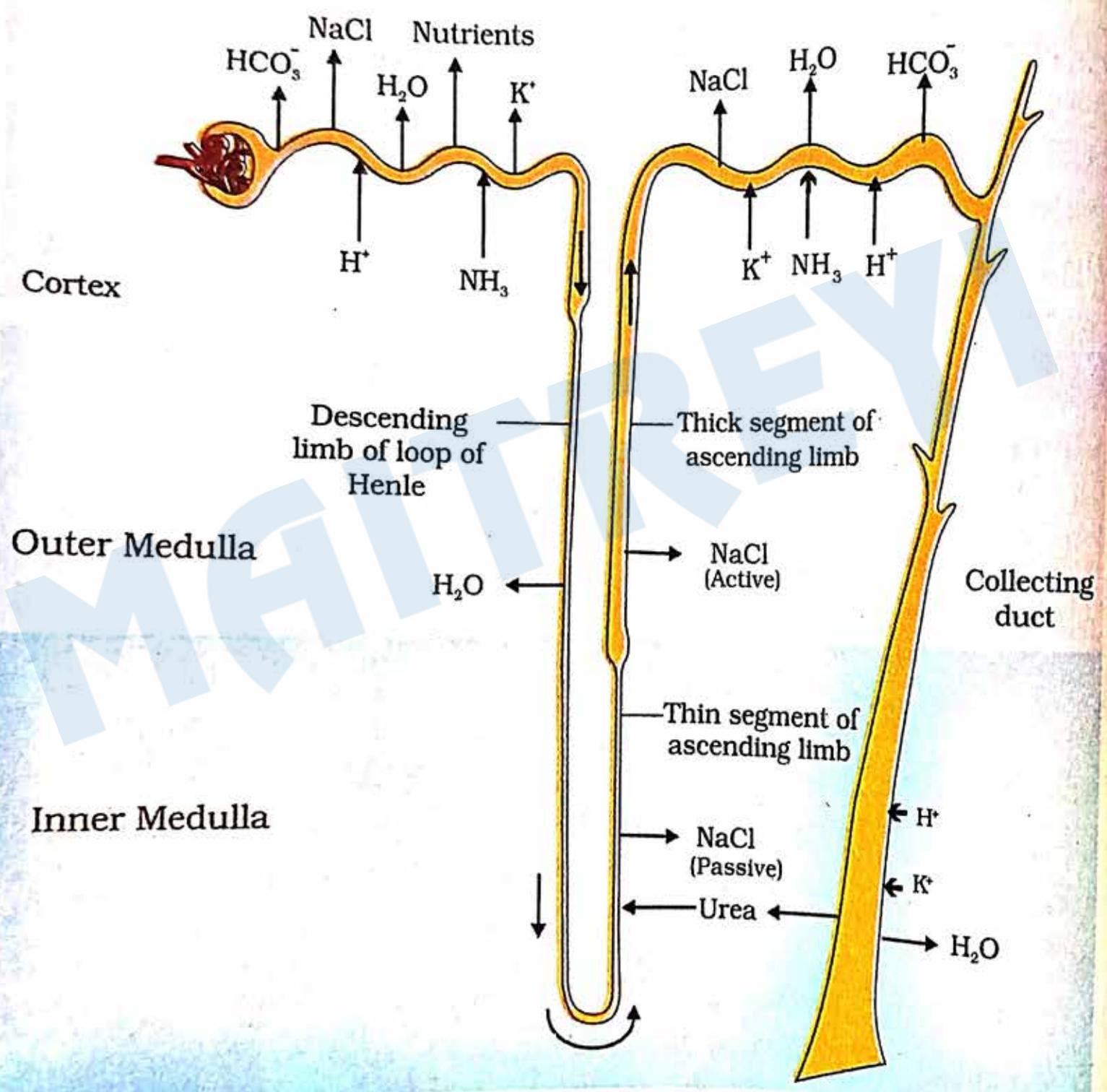

10 Reabsorption and secretion of major substances at different parts of nephron (arrows indicate direction of movement of materials.)

4 MARKS DIAGRAMS

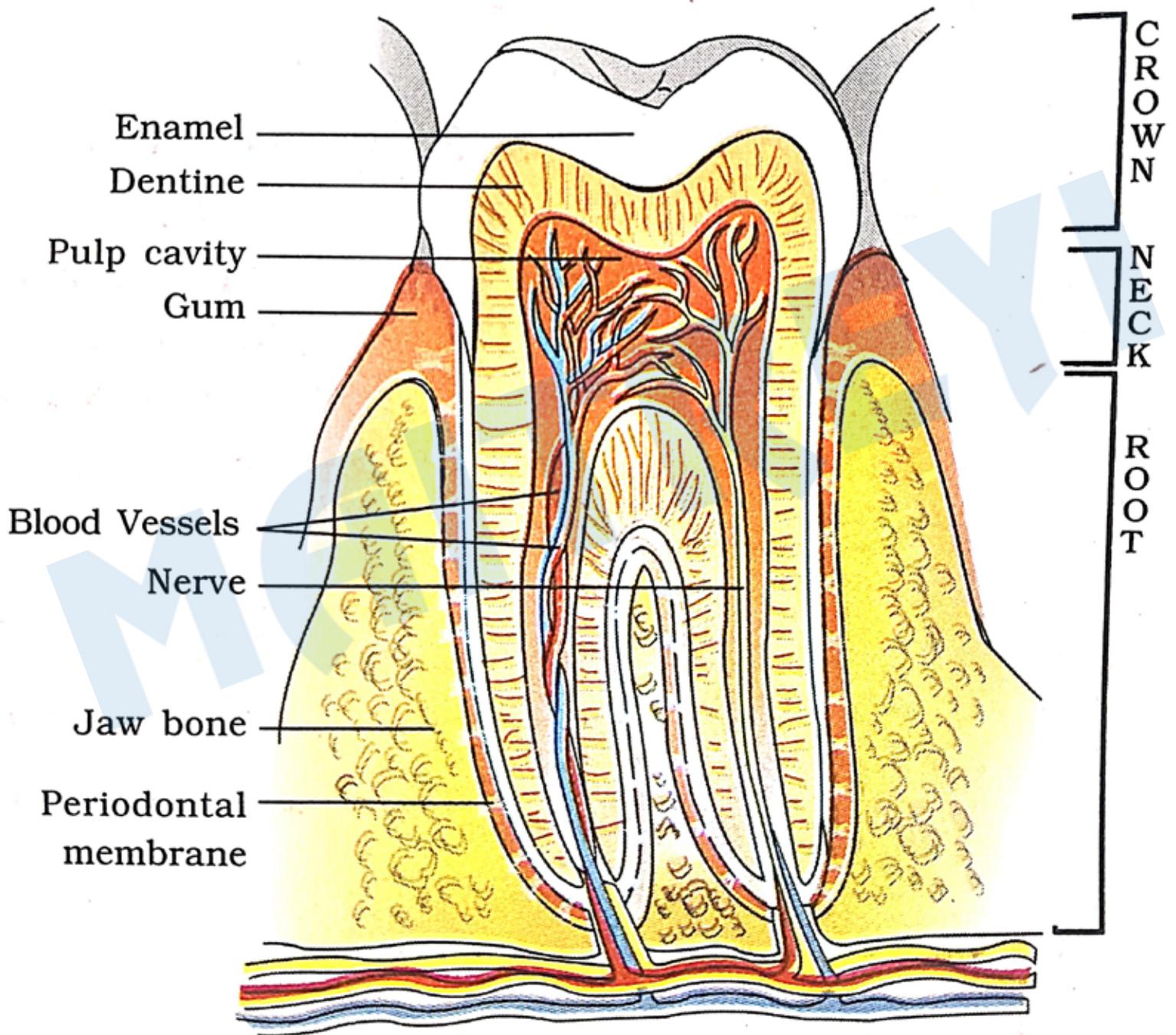

Figure 1.3 L.S. of tooth

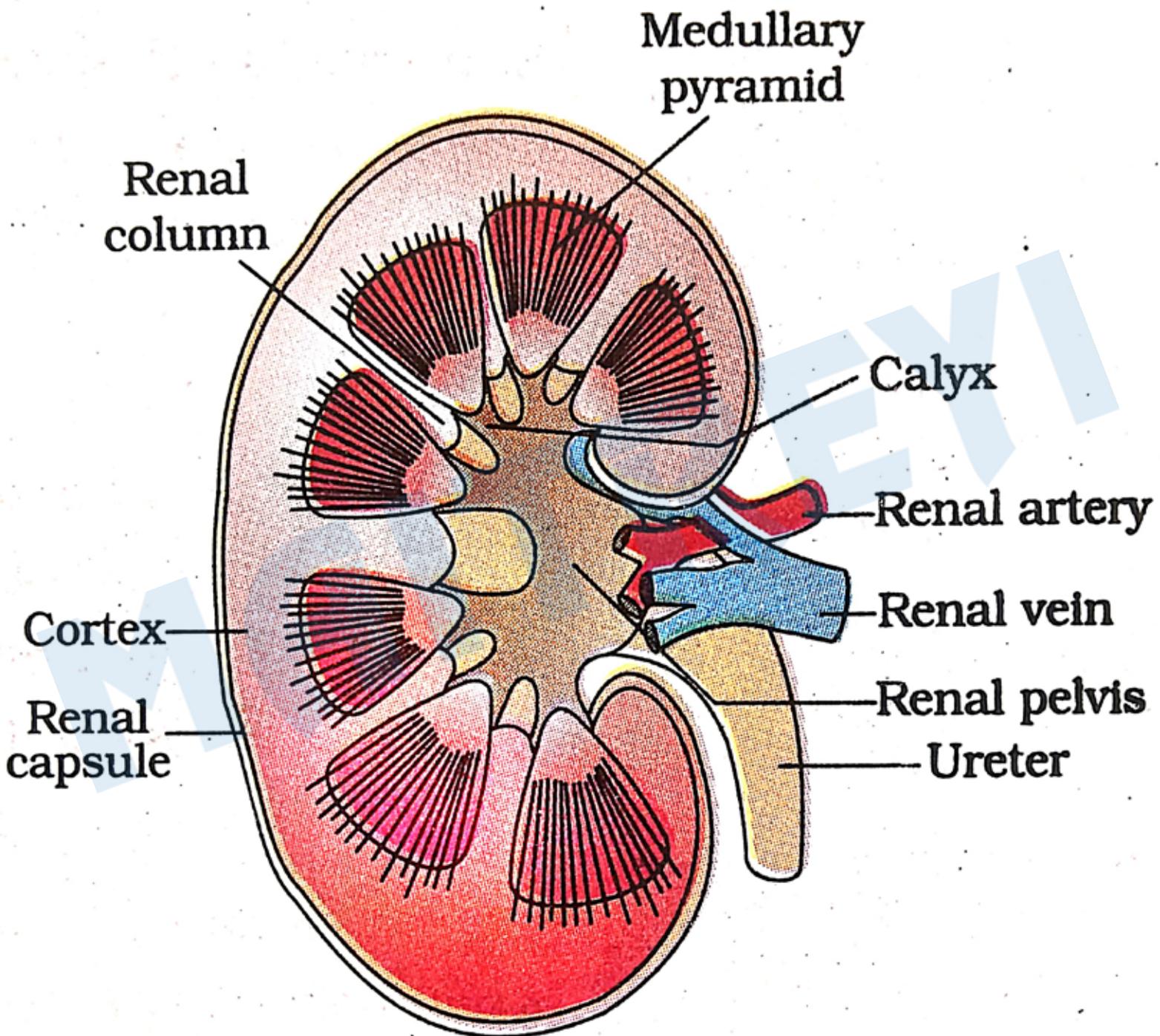

Figure 2.7 L.S of Kidney

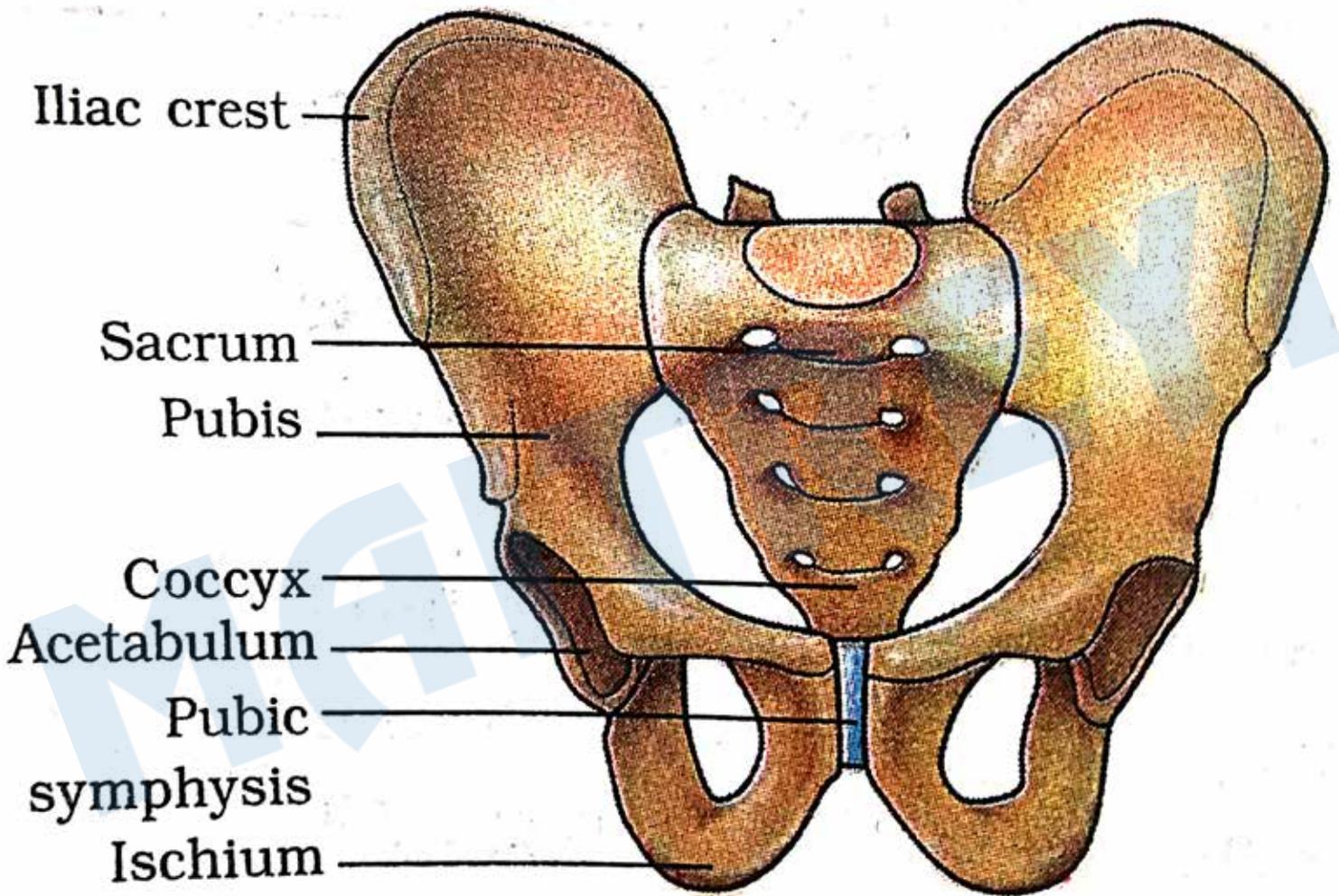

Figure 3.12 Pelvic Girdle with a part of the vertebral column

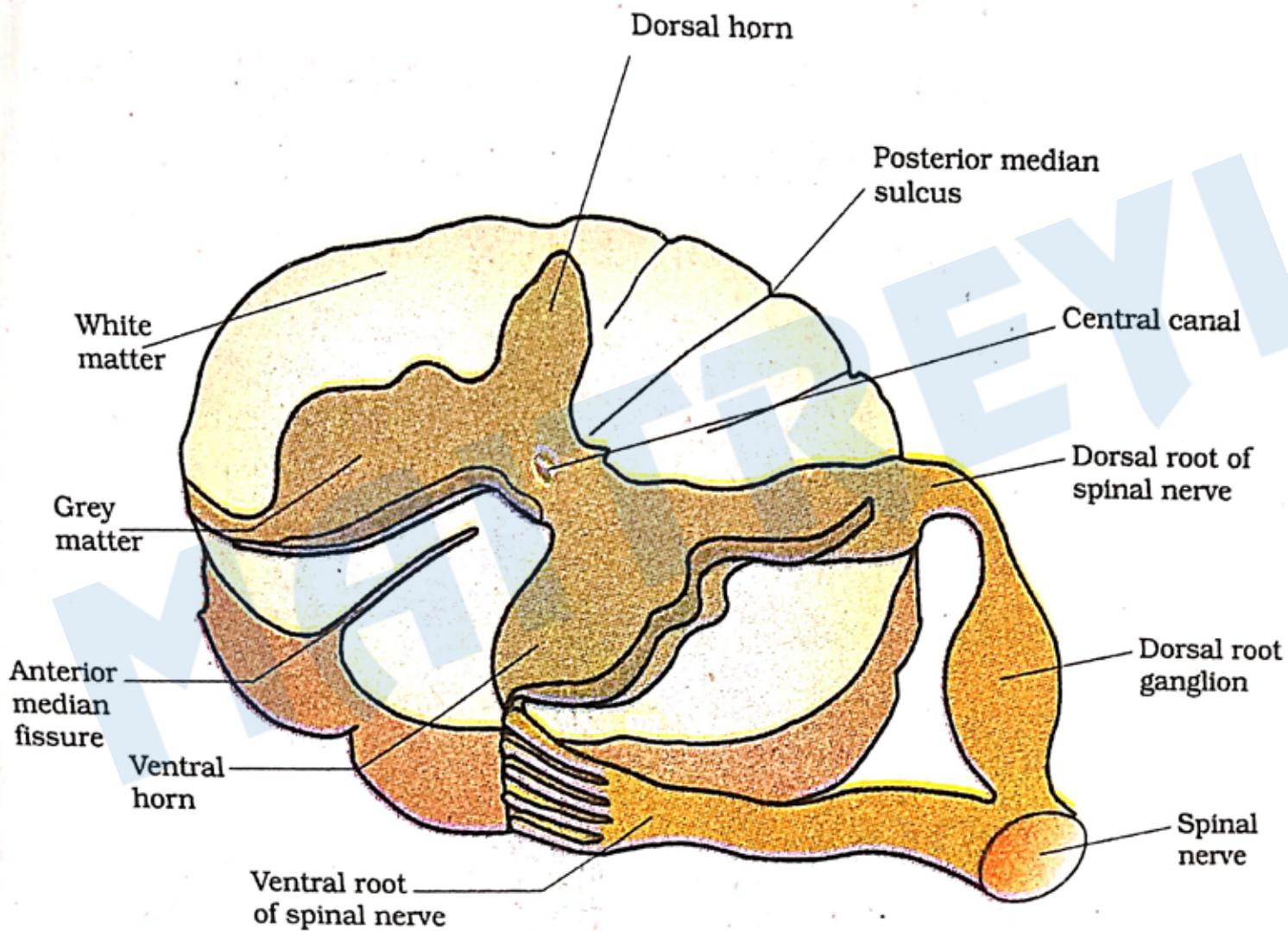

Figure 3.16 T.S of spinal cord

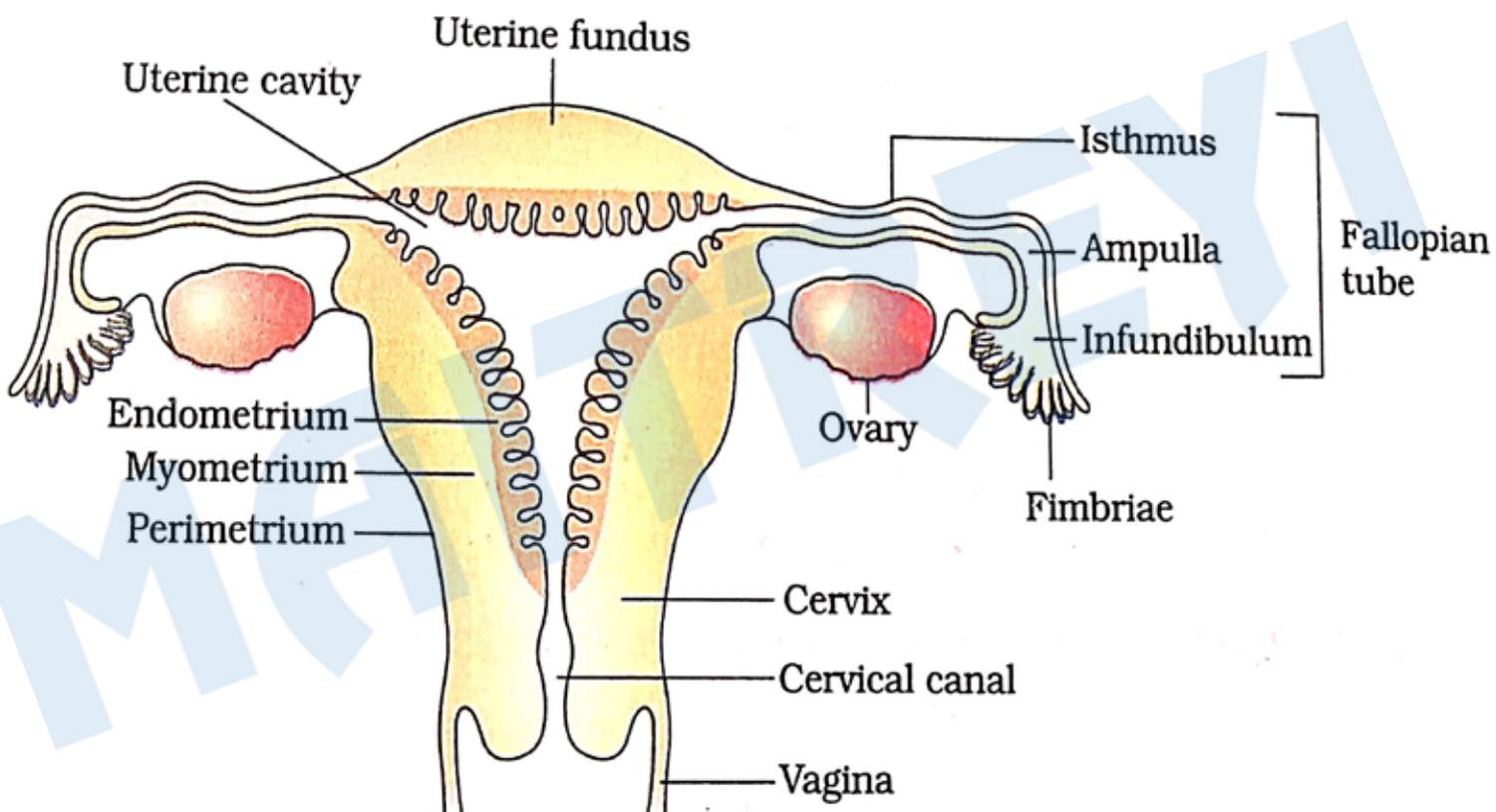

Figure 5.3(b) Diagrammatic sectional view of the female reproductive system